

This is a provisional PDF only. Copyedited and fully formatted version will be made available soon.

## **Three-dimensional printed trachea helps to design tailored treatment for tracheobronchomalacia**

**Authors:** Robert Dziedzic, Gustaw Rzyman, Witold Rzyman

**Article type:** Clinical image

**Received:** November 26, 2019.

**Accepted:** December 9, 2019.

**Published online:** December 13, 2019.

**ISSN:** 1897-9483

This is an Open Access article distributed under the terms of the Creative Commons Attribution-NonCommercial-ShareAlike 4.0 International License ([CC BY-NC-SA4.0](https://creativecommons.org/licenses/by-nc-sa/4.0/)), allowing third parties to copy and redistribute the material in any medium or format and to remix, transform, and build upon the material, provided the original work is properly cited, distributed under the same license, and used for noncommercial purposes only. For commercial use, please contact the journal office at [pamw@mp.pl](mailto:pamw@mp.pl).

**Title:** Three-dimensional printed trachea helps to design tailored treatment for tracheobronchomalacia

### **Authors**

Robert Dziejczak<sup>1</sup>, Gustaw Rzyman<sup>2</sup>, Witold Rzyman<sup>1</sup>

### **Institutions**

1. Department of Thoracic Surgery, Medical University of Gdansk, Gdansk, Poland
2. Department of Mechatronics and High Voltage Engineering, Gdansk University of Technology, Gdansk, Poland

**Short title:** 3D-printed trachea in the treatment for tracheobronchomalacia.

### **Corresponding author**

Robert Dziejczak MD, PhD

Medical University of Gdansk, Department of Thoracic Surgery

Skłodowska-Curie 3a st, 80-210, Gdansk, Poland

Telephone: +48 58 349 31 42

Fax: +48 58 349 31 40

Email: [dziejczak@gumed.edu.pl](mailto:dziejczak@gumed.edu.pl)

**Conflict of interest:** none declared

Tracheobronchomalacia is a rare disease of the central airways that is manifesting by impaired ventilation with expiratory collapse of the tracheal wall [1]. Patients with severe symptoms and confirmed obstruction of the central airways, can be offered an operation – tracheobronchoplasty.

Thirty-nine-year-old male patient suffered from diabetes and asthma required multiple hospitalizations due to exacerbations of respiratory failure. Problems with recurring episodes of wheezing, coughing, shortness of breath were a real distress for the patient. As a result of further diagnostic investigation, the patient was diagnosed with tracheobronchomalacia with dynamic narrowing of thoracic trachea and main bronchi.

A computed tomography (CT) of the chest with gating the respiratory phases (4D-CT), bronchofiberoscopy have shown narrowing of the airways during expiratory phase. To plan the operation we have performed 3-dimensional (3D) visualization and created the airway pattern transformed to a 3D-printed plastic model. A model was made by GE-AW Suite, *Autodesk Inventor* and *Monkeyfab Prime3D* software followed by printing using polylactide filament [2].

Through right posterolateral thoracotomy the trachea and main bronchi were exposed after ligation of the azygous vein. The membranous wall of the trachea and main bronchi was plicated and narrowed with a polipropylen mesh by the series of 4 mattress sutures. A narrowing of the membranous wall was obtained, which resulted in the satisfactory widening of the trachea and the main bronchi. Patient was extubated in the first day and required bronchofiberoaspiration and antibiotic therapy due to respiratory infection.

Control bronchoscopies in 3<sup>rd</sup>, 6<sup>th</sup> and 12<sup>th</sup> month after the operation have shown satisfactory widening of the airways. Although no improvement in spirometry results (FEV1% 33 vs 27) was observed, the patient felt a significant improvement after surgery. St. George Respiratory Questionnaire (SGRQ) indicates that the symptoms have subsided and persist for more than a year after the operation. Both components of the SGRQ test, i.e.

Symptoms Score, Activity Score and Impact Score as well as Total Score before and more than a year after surgery were: 95, 93, 94, 94 and 49, 30, 8, 22 respectively.

Tracheobronchoplasty, the method of sewing a mesh into a membranous wall is considered to be an effective method of treatment of tracheobronchomalacia [3,4]. This intervention requires meticulous preparation and design of implanted materials preoperatively. The 4D-CT reconstruction enables to visualise the tracheal shape and helps to design meshes and rings that should be prepared in detail due to anticipated anatomical circumstances. Low resolution and inability to directly create a 3D-model are the main limitation of CT, so in this case it does not fully meet requirements. Therefore, the solution is rapid prototyping. Addition of 3D-printing of the trachea gives furthermore comfortable situation for the surgeon in the planning of operation strategy. The rarity of this condition, and especially the particularly wide extension of the membranous wall, prompted the authors to look for any available means to effectively plan the operation.

In conclusion, the three-dimensional model of the airways printed in preparation for non-standard surgical treatment can help in planning details of the surgery.

### **Acknowledgements:**

We would acknowledge constructive suggestions during the planning of the treatment, provided by Douglas J. Mathisen, MD (Division of Thoracic Surgery, Massachusetts General Hospital, Boston, MA, USA).



## References

- [1] Murgu SD, Colt HG. Tracheobronchomalacia and excessive dynamic airway collapse. *Respirology*. 2006; 11: 388–406.
- [2] Rengier F, Mehndiratta A, von Tengg-Kobligk H, et al. 3D printing based on imaging data: review of medical applications. *Int J Comput Assist Radiol Surg*. 2010; 5: 335–341.
- [3] Wright CD, Mathisen DJ. Tracheobronchoplasty for tracheomalacia. *Ann Cardiothorac Surg* 2018; 7: 261–265.
- [4] Grillo HC. Surgery for Tracheomalacia, Tracheopathia Osteoplastica, Tracheal Compression, and Staged Reconstruction of the Trachea. In: Grillo HC. *Surgery of the Trachea and Bronchi*, Hamilton, Ontario: BC Decker Inc; 2004: 645–663.

A



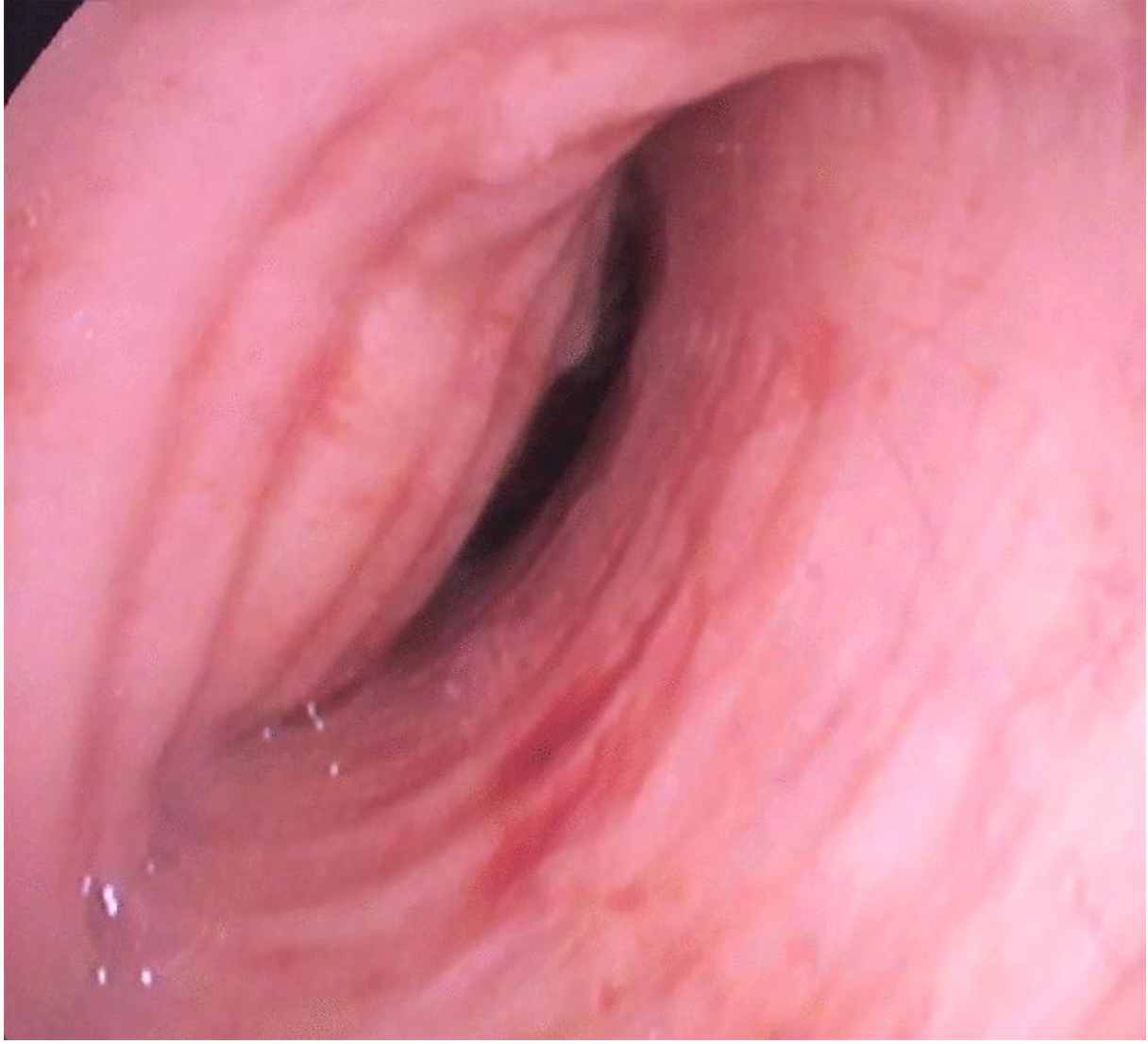

**B**

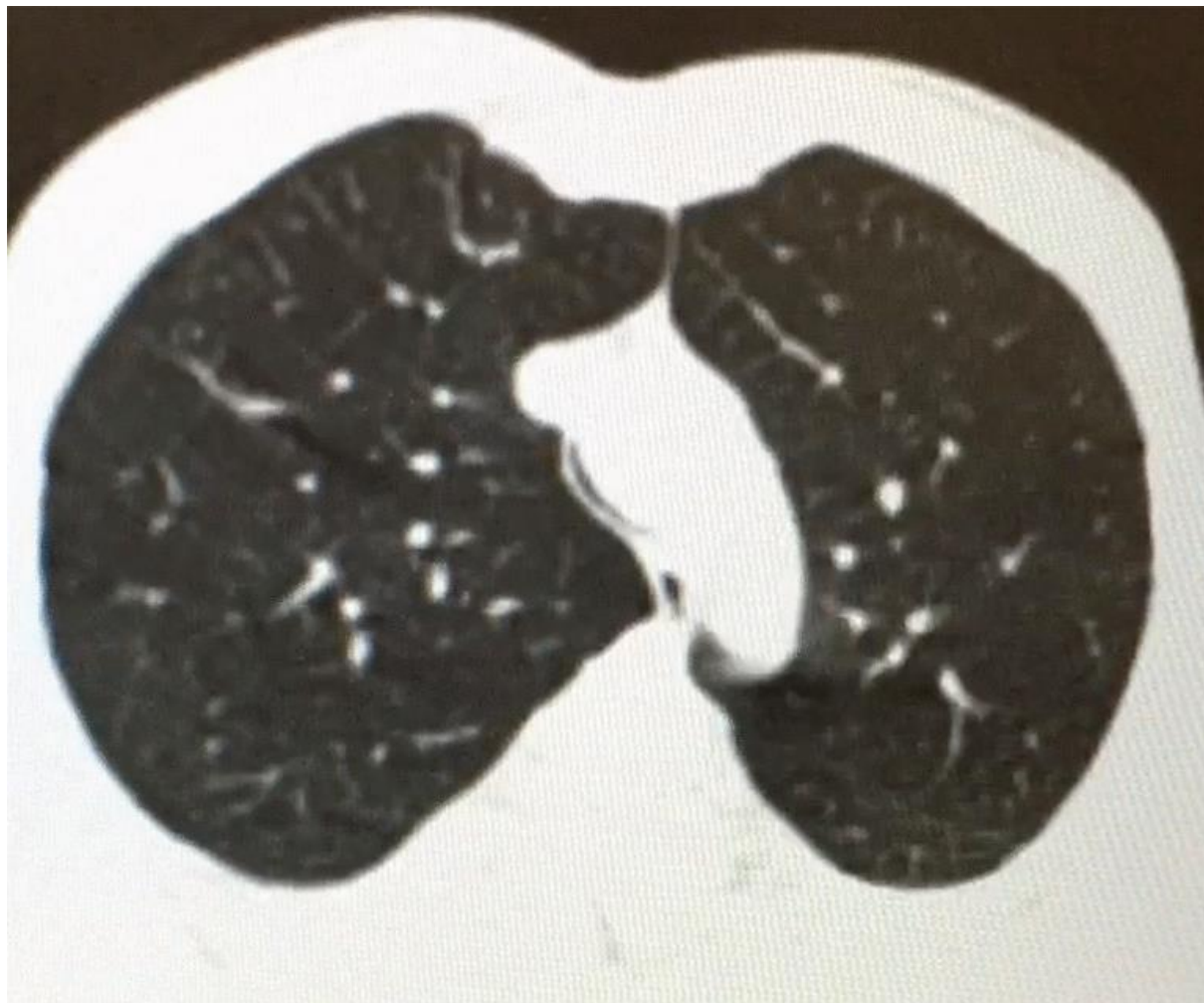

c





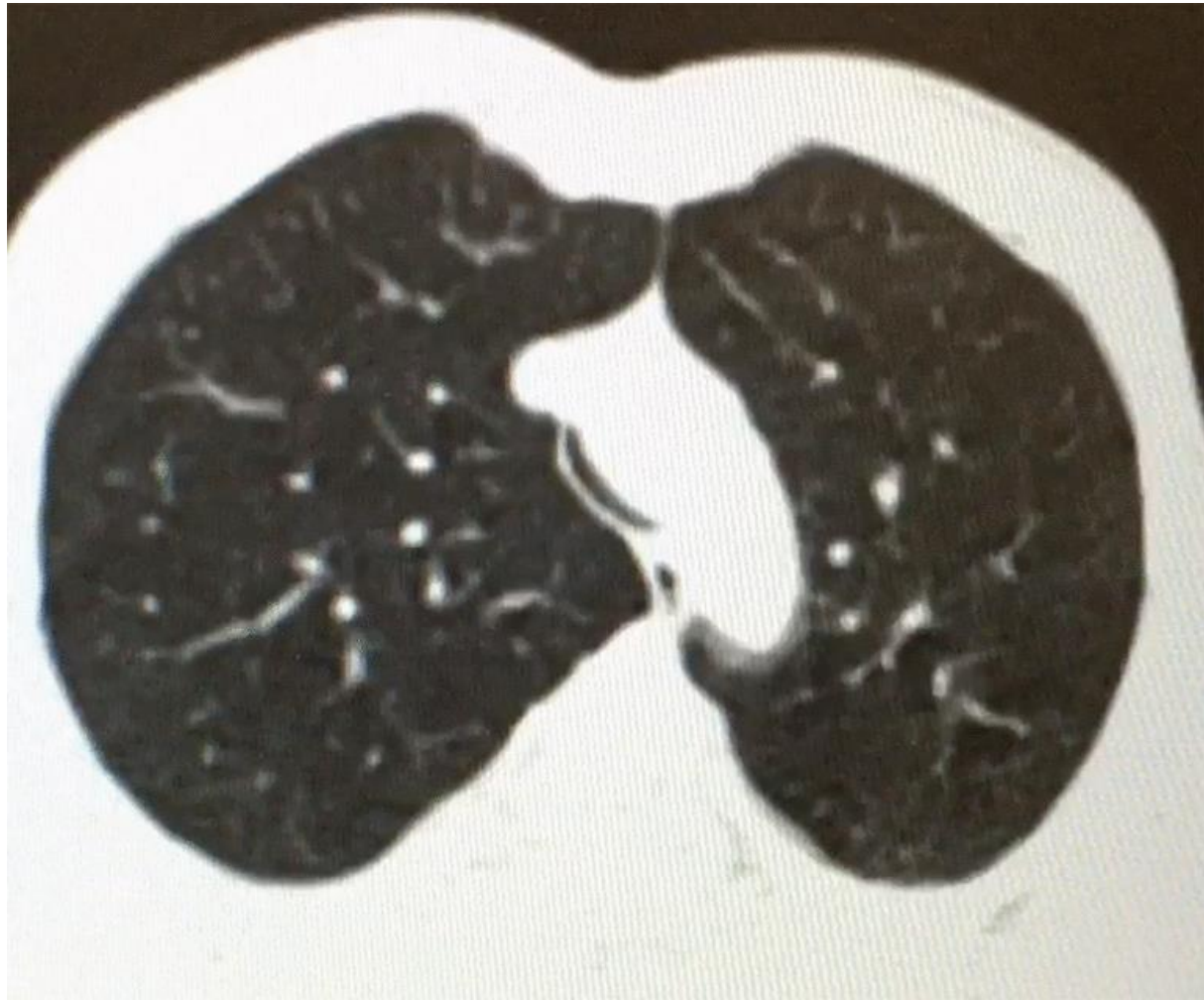

D



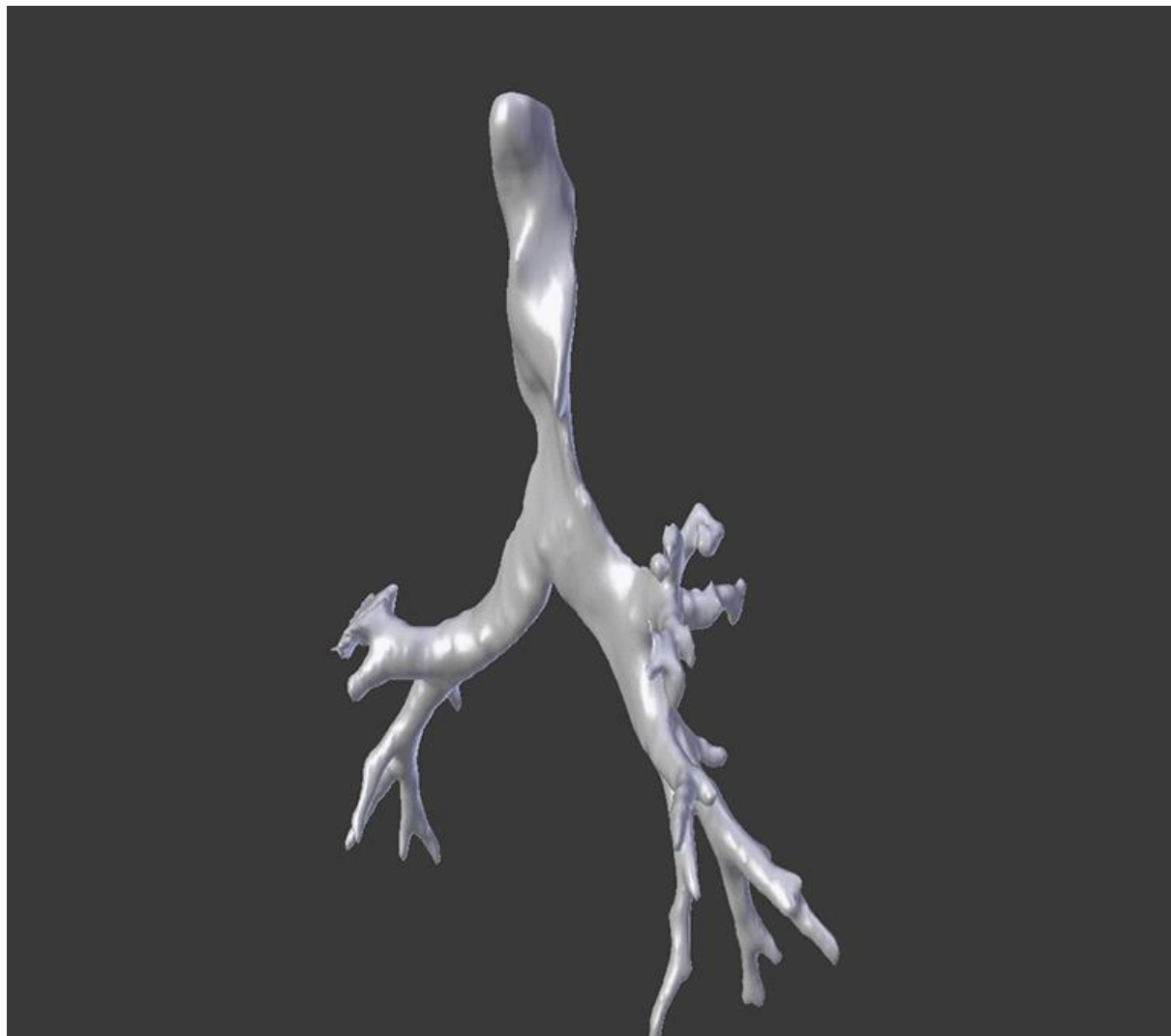

E



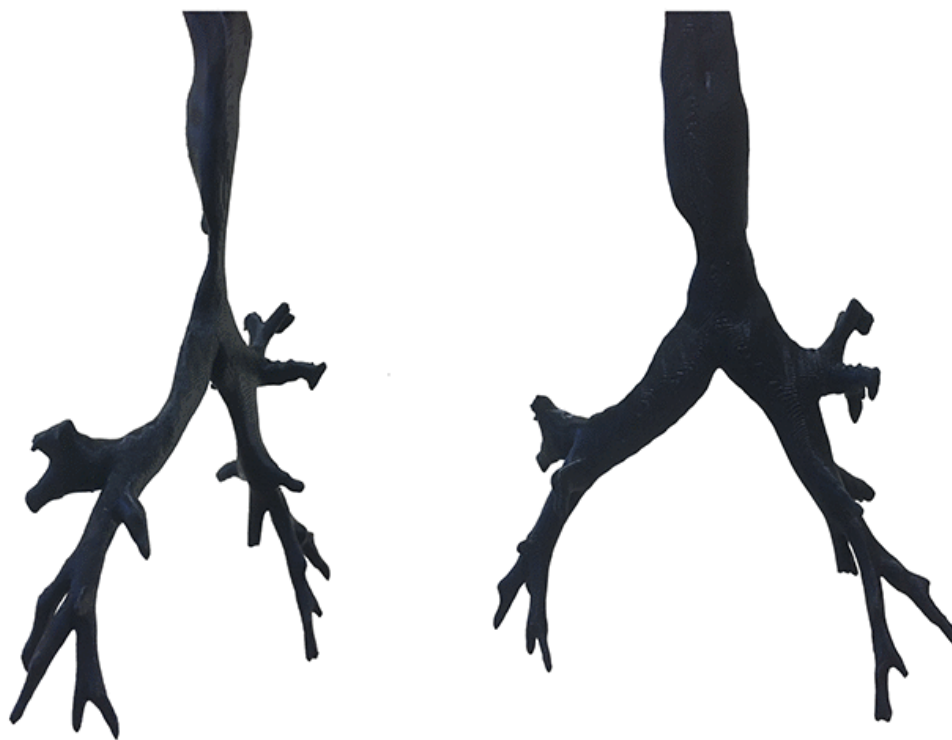

**F**

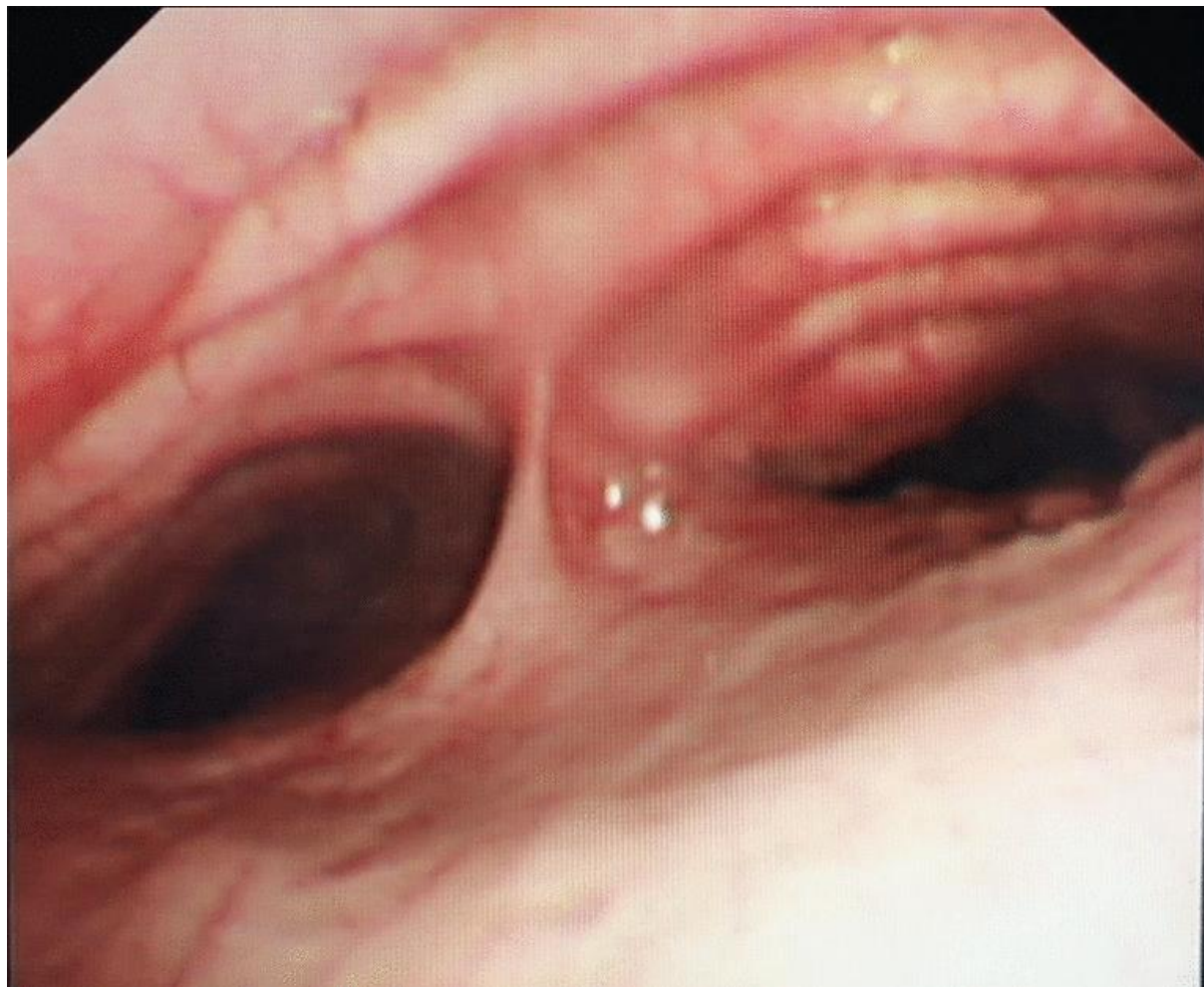

Figure 1. A bronchoscopy is showing critical tracheal stenosis (A), an arrow is indicating membranous wall of the trachea, (B) expiration and (C) inspiration phase of breathing on dynamic tomography. (D) Virtual model of airways, (E) 3-dimensional printed model. (F) bronchoscopy performed in follow-up is showing wide lumen of the trachea and main bronchi.